Grand J Urol 2023;3(1):31-34 DOI: 10.5505/GJU.2022.53824



An Extremely Rare Case: A "Hanging" Bladder Stone Concurrent with Bladder Cancer

Çok Nadir Bir Olgu: Mesane Kanseri ile Eş Zamanlı "Asılı" Bir Mesane Taşı

Kaan Karamik , Mehmet Kisaarslan

Department of Urology, Korkuteli State Hospital, Antalya, Türkiye

Cite as: Karamik K, Kisaarslan M. An extremely rare case: A "hanging" bladder stone concurrent with bladder cancer. Grand J Urol 2023;3(1):31-34.

Submission date: 01 September 2022 Acceptance date: 28 October 2022 Online first: 02 November 2022 Publication date: 20 January 2023

Corresponding Author: Kaan Karamik / Korkuteli State Hospital, Department of Urology, Antalya, Türkiye / kaankaramik@gmail.com ORCID ID: 0000-0001-8288-5313

Abstract

A hanging bladder calculus on the dome of the bladder is rarely seen, and a hanging bladder stone concurrent with bladder cancer is observed even rarer. Herein, we report a 76-year-old male patient presenting with lower urinary tract symptoms and recurrent urinary tract infection. A hanging stone on the dome of the bladder was seen and treated endoscopically. We also coincidentally found and resected a suspicious lesion which was diagnosed as low-grade papillary urothelial carcinoma.

Keywords: hanging bladder stone, bladder cancer, nonabsorbable suture, foreign body

Öz

Mesane kubbesinde asılı bir mesane taşı nadir görülür ve eşzamanlı mesane kanseri ile birlikte asılı bir mesane taşı daha da nadir görülür. Burada alt üriner sistem semptomları ve tekrarlayan üriner sistem enfeksiyonu ile başvuran 76 yaşında bir erkek hastayı sunuyoruz. Mesane kubbesinde asılı bir taş saptandı ve endoskopik olarak tedavi edildi. Ayrıca tesadüfen saptanan şüpheli lezyonu rezeke ettik ve düsük dereceli papiller ürotelyal karsinom teshisi kondu.

Anahtar kelimeler: asılı mesane taşı, mesane kanseri, emilemeyen sütur, yabancı cisim

ORCID ID: M. Kisaarslan 0000-0003-3500-9200

Introduction

Bladder calculi occur most commonly as a result of either migration from the upper urinary tract or in the presence of predisposing conditions such as bladder outlet obstruction, neurogenic bladder dysfunction, intravesical foreign body, bladder augmentation, and urinary diversion [1]. Although stone formation around a foreign body in the bladder is common, the presence of a bladder stone around a foreign body with a bladder tumor is a very rare condition. We report the case of a patient who was admitted to our clinic with lower urinary tract symptoms (LUTS), recurrent urinary tract infection (UTI), and a hanging bladder stone formed around a nonabsorbable suture material and concurrent bladder tumor.

Case

A 76-year-old male patient applied to our urology outpatient clinic with complaints of persistent dysuria, urinary frequency, urgency and recurrent UTI persisted for a year. Despite adequate antibiotic and analgesic therapy, the complaints of the patient had continued. Physical examination was unremarkable, and digital rectal examination revealed normal prostate. The patient had a history of open prostatectomy for benign prostatic hyperplasia 16 years ago. There was no history of cancer in the

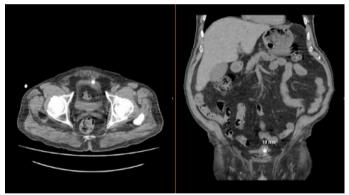

Figure 1. 10 mm bladder stone in horizontal and sagittal sections on computer tomography

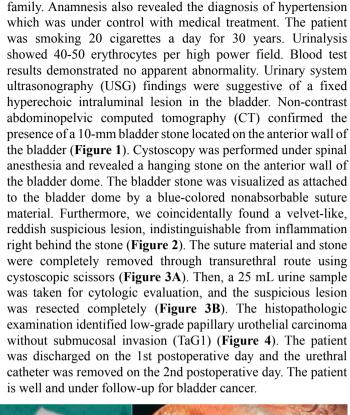

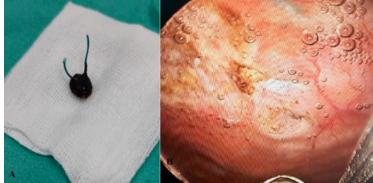

Figure 3. A: Removed hanging bladder stone B: Appearance at the end of the surgery

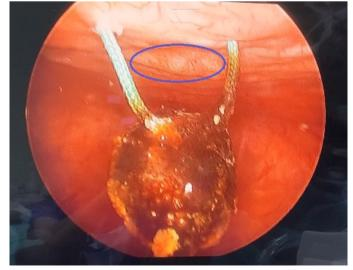

Figure 2. A hanging bladder stone and suspicious lesion (blue circle) at the dome of bladder



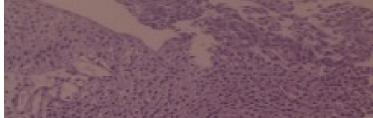

Figure 4. The papillary structure with vascular cores is lined by pleomorphic ovalround urothelial epithelium with hyperchromatic nuclei with marked loss of polarity

Discussion

Bladder stones constitute 5% of all urinary tract stones and males are more frequently affected [2]. Bladder stones are traditionally classified as primary, secondary, and migrant. Secondary stones occur as a result of predisposing conditions such as bladder outlet obstruction, neurogenic bladder dysfunction, foreign bodies, renal transplantation, bladder augmentation, and urinary diversion. Foreign bodies, such as suture materials, and a migrated intrauterine device, may serve as niduses for stone formation [3,4]. This complication may develop in cases where the nonabsorbable suture had penetrated through the bladder wall after previous surgery performed in close proximity to the bladder.

A hanging bladder calculus on the dome of the bladder is rarely seen, and very few such cases of a hanging bladder stone have been reported after gynecological surgeries, emergency laparotomy, renal transplantation, and herniorrhaphy [3,5-10]. In all cases a hanging bladder stone formed around a nonabsorbable suture penetrated into the bladder lumen have been observed. Nonabsorbable sutures in the bladder cavity act as niduses and facilitate stone formation. The symptoms associated with bladder stones were urinary frequency, dysuria, hematuria, and recurrent UTI. Similarly, our patient presented with LUTS and recurrent UTI. Diagnostic tools used to confirm the presence of a hanging or classic bladder stone are USG. abdominal radiography, or CT scan. Although X-ray film is important for primary evaluation of a bladder stone, it fails to detect radiolucent stones. Bladder stones are usually mobile inside the bladder cavity and accumulate at the bottom of the bladder. Conversely, hanging bladder stones are seen as nonmobile and fixed onto the bladder wall. CT is a very valuable diagnostic tool for confirmation of a hanging bladder stone.

Minimally invasive successful techniques for the treatment of hanging bladder stones have been reported as in our case [3,5,7]. Endoscopy is an effective and safe method to reduce the risk of complications and shorten hospital stays. However, dense fibrous tissue may form around the suture in the bladder wall and endoscopic removal of the stone and suture may not be possible, and in this case, open surgery becomes the only treatment alternative. Nonetheless, treatment of hanging stone has a high success rate and recurrence after stone removal surgery has not been reported so far.

Limited number of studies in the literature have investigated the concomitancy between bladder stones and bladder cancer. Inflammation is likely to have a key role in malignant transformation [11]. The bladder stones may cause chronic mucosal injury, inflammation and consequently trigger the tumor development and growth. Chronic bladder irritation is a known predominant risk factor for squamous cell carcinoma of the bladder. A recent meta-analysis has demonstrated a statistically significantly increased risk of bladder cancer in patients with bladder stones [12]. However, the histopathological type of bladder cancer was not specified in this study. There is a paucity of knowledge about bladder cancer diagnosed with concomitant bladder stone due to the rarity of this condition.

To the best of our knowledge, this case is the first report of a hanging bladder stone presenting with a concurrent bladder tumor. Considering that the patient had been smoking for 30 years, in this case, it could be wrong to say that bladder stone was a predis posing factor for bladder cancer. However, it is a fact that bladder stones increase the risk of bladder cancer. Therefore, cystoscopy should be performed carefully during stone treatment, especially in patients with a smoking history. Additionally, urine cytology test should be performed.

In conclusion, inadvertent penetration of nonabsorbable suture material into the bladder lumen should be avoided during surgical interventions performed in close proximity to bladder in order to prevent bladder stone formation around the suture material. A detailed patient's medical history is essential to prompt the correct diagnosis. Finally, in patients with a bladder stone and smoking history, we suggest performing urine cytology tests to detect the presence of any metaplasia, dysplasia, or malignancy.

Ethics Committee Approval: N/A.

Informed Consent: An informed consent was obtained from the patient.

Publication: The results of the study were not published in full or in part in form of abstracts.

Peer-review: Externally peer-reviewed.

Authorship Contributions: Any contribution was not made by any individual not listed as an author. Concept – K.K., M.K.; Design – K.K., M.K.; Supervision – K.K., M.K.; Resources – K.K., M.K.; Materials – K.K., M.K.; Data Collection and/or Processing – K.K., M.K.; Analysis and/or Interpretation – K.K., M.K.; Literature Search – K.K., M.K.; Writing Manuscript – K.K., M.K.; Critical Review – K.K., M.K.

Conflict of Interest: The authors declare that they have no conflict of interest.

Financial Disclosure: The authors declare that this study received no financial support.

References

- [1] Douenias R, Rich M, Badlani G, Mzaor D, Smith A. Predisposing factors in bladder calculi. Review of 100 cases. Urology 1991;37:240-3. https://doi.org/10.1016/0090-4295(91)80293-g
- [2] Schwartz BF, Stoller ML. The vesical calculus. Urol Clin North Am 2000;27:333-46. https://doi.org/10.1016/s0094-0143(05)70262-7
- [3] Lu CM. Intravesical stone formation several years after hysterectomy: a case report. J Med Case Rep 2013;7:230. https://doi.org/10.1186/1752-1947-7-230
- [4] Ozsoy C, Tas S, Karamik K, Anil H, Erol I, Islamoglu E. Vesical Calculus Formation in a 34 Week Pregnant Patients Bladder; Due to Migrated Copper-T Intrauterine Contraceptive Device. New J Urol 2019;14:194-7. https://doi: 10.33719/yud.511573
- [5] Koseoglu H, Akman RY. Suture Related Iatrogenic Bladder Stone. J Urol Surg 2014;1: 44-5. https://doi.org/10.4274/jus.148
- [6] Shaheen A, Vetrichandar S. Hanging vesical calculus: a rare case report. J. Evolution Med. Dent Sci 2016;5:4142-44. https://doi:10.14260/jemds/2016/946

- [7] Agrawal M, Gite VA, Sane M, Sengol J. Hanging vesical stone in post-transplant recipient delayed and unusual complication. Indian J Transplant 2020;14:156-8. https://doi.org/10.4103/ijot.ijot_48_19
- [8] Mahdavi A, Mostafavi H. Hanging Bladder calculi Secondary to Misplaced Surgical Suture. Iran J Radiol 2015;12:e11303. https://doi.org/10.5812/iranjradiol.11303
- [9] Julian AS, Agil A. Hanging bladder stone due to misplaced surgical suture several years after hysterectomy: A case report. Int J Surg Case Rep 2021;89:106586. https://doi.org/10.1016/j.ijscr.2021.106586
- [10] Su CM, Lin HY, Li CC, Chou YH, Huang CH. Bladder stone in a woman after cesarean section: a case report. Kaohsiung J Med Sci 2003;19:42-4. https://doi.org/10.1016/S1607-551X(09)70447-4
- [11] Michaud DS. Chronic inflammation and bladder cancer. Urol Oncol 2007;25:260-8. https://doi.org/10.1016/j.urolonc.2006.10.002
- [12] Yu Z, Yue W, Jiuzhi L, Youtao J, Guofei Z, Wenbin G. The risk of bladder cancer in patients with urinary calculi: a metaanalysis. Urolithiasis 2018;46:573-9. https://doi.org/10.1007/s00240-017-1033-7